

The Role Of Neuro-Imaging Techniques In Prediction Of Stroke

R. Maharishi^{1*}, Maya Rathnasabapathy²

¹Cognitive Lab, Psychology, School of Social Sciences and Languages, Vellore Institute of Technology, Chennai.

²Cognitive Lab, Psychology, School of Social Sciences and Languages, Vellore Institute of Technology, Chennai.

*Corresponding author E-mail: maha.rishir2014@vit.ac.in

Abstract

At present there are many techniques and methods are used to measuring brain injuries or functions of the brain in the modern medicine scenario. A critical goal of this research study is that the stroke has classified the location and volume of the lesion for treatment. In the stroke assessment most commonly used brain imaging techniques are administered to evaluate the position of pathology and its functions. Any types of stroke it may be it will be assessed based on the Neuro-imaging methods like Computerized Tomography (CT scan), Magnetic Resonance Imaging (MRI scan), Functional Magnetic Resonance Imaging (fMRI), Electroencephalography (EEG), Tissue Plasminogen Activator (Tpa), Transcranial Magnetic Stimulation (TMS). These neuroimaging techniques are excellent technical development to the current state wherein these methods provide physiological information highly relevant to the stroke patient. And also the study is exploring how the neuroimaging techniques are making a significant impact on the neuropsychological functions of stroke patients.

Keywords: fMRI, MRI, EEG, PET, CT, TMS, Tpa and Stroke.

1. Introduction

Even though cutting-edge medicine has produced several top-notch methods for measuring brain injury, modern-day strategies for measuring mind feature in complicated clinical settings are very constrained (Burke Quinlan et al. 2015). However, a way that might provide a measure of neural function in this setting accurately and unexpectedly may want to have a high impact on medical decision-making. That is likely to be particularly authentic inside the context of stroke, where each neural injury and neural characteristic has been shown to make a contribution to impairment (Finnigan and van Putten 2013).

While valid techniques for characterising neural damage after stroke are well set up, and in routine clinical use, perfect methods for portraying practical consequences of a stroke on the mind are nonetheless a research topic, particularly inside the setting of acute stroke. There are many traditional methods using to measure neural function like Computerized Tomography (CT scan) (Marshall et al. 2009), Magnetic Resonance Imaging (MRI scan), Functional MRI (Saur et al. 2010), Electroencephalography (EEG) (Kerr et al. 2011), Tissue Plasminogen Activator (Tpa) (Stinear et al. 2007) and Transcranial Magnetic Stimulation (TMS) (Liepert et al. 2000).

2. Computed Tomography (CT Scan)

The routinely used imaging method in acute stroke is CT, which allows segregation among ischemic stroke and hemorrhagic, extent of the lesion, the volume of the lesion and localisation and assists in decision-making concerning the administration of doubtlessly risky stroke treatment plans together with thrombolysis and endovascular thrombectomy. The prognosis for stroke healing is likewise associated with the site of ischemic

brain injury: Strokes inside the separate location has been related to increased mortality (Wintermark M, Ko NU, Smith WS, et al.). Preliminary infarct volume determined inside seventy-two h of ischemic stroke onset was a self-determining predictor of the result at 90 days, along with National Institutes of Health Stroke Scale (NIHSS) score and age. (Lin K, Rapalino O, Law M, et al., 2008). Lesions sited in the inner pod verified a worse prognosis for remedial of hand motor characteristic at one year than strokes within the corona radiata or motor cortex (Gasparotti R et al., 2009). Proof of brain oedema estimates that poor outcome after non-lacunar ischemic stroke (Srinivasan A, Goyal M, et al., 2006). In a potential examine of patients with acute ischemic stroke, anterior choroidal infarcts have been located to have an intermediate lengthy-time period diagnosis among vast artery territory hemispheric infarcts and lacunar infarcts (Konstas A et al., 2009).



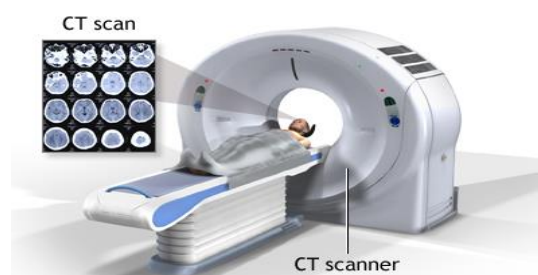

(Copyright by ADAM (URAC) American Accreditation Health Care Commission)

Figure 1: Computed Tomography (CT Scan)

3. Magnetic Resonance Imaging (MRI Scan)

Even small stroke lesions can easily identify by high-resolution structural MRI, but about the size of lesions to medical impairment and final functional results are difficult, specifically because tiny injuries of the subcortical white matter or disproportionate scientific disturbances can produce by brainstem (Lansberg M G et al., 2012). Even small stroke lesions can easily identify by high-resolution structural MRI, but about the size of lesions to medical impairment and final functional results are awkward, specifically because small injuries of the subcortical white matter or disproportionate scientific disturbances can produce by the brainstem. Therefore, we also should consider the lesion area (Ryoo S et al., 2012; Bodle J D et al., 2013).

For the ischemic lesion is mainly responsible by the corticospinal tract and it is a predominantly essential thing, limiting the upper limb motor recovery, Even as the impact on gait is less mentioned (Ma N et al., 2010). Excessive white matter disorder can also be an impartial predictor of reduced functional outcome. Visualised on non-contrast CT, Hemorrhagic transformation (HT), or T2-weighted MRI sequences is a biomarker of the doubtlessly downbeat outcome (Jie Zhang et al., 2014).



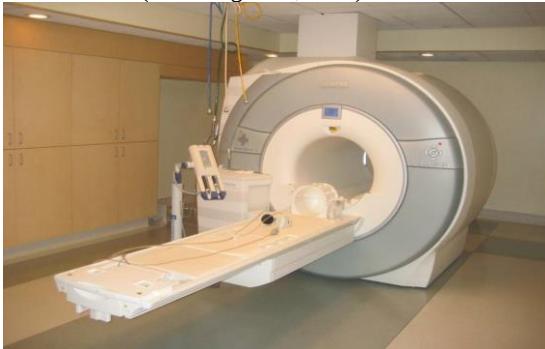

Copyright: <https://www.cedars-sinai.edu/Patients/Programs-and-Services/Imaging-Center/For-Patients/Exams-by-Procedure/MRI/>
Figure 2: Magnetic Resonance Imaging (MRI Scan)

Diffusion-weighted imaging (DWI) offers, high, an early and sensitive measure of each the dimensions and vicinity of ischemic brain lesions. In sufferers with non-lacunar strokes inside the anterior circulation, lesion extent assessed by way of DWI further to age and the NIHSS score became an unbiased predictor of outcome, keeping apart patients with a final BI above or below 85 (Davalos A et al., 2004). DWI lesion quantity substantially expanded the power of a few, however not all prediction models; but, this effect becomes not substantial sufficient to be a clinically significant different investigation [45].



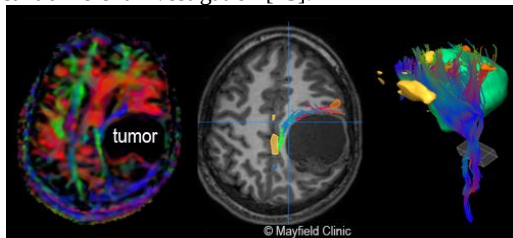

(A)

Copyright: mayfieldclinic.com, Diffusion tensor imaging (DTI)



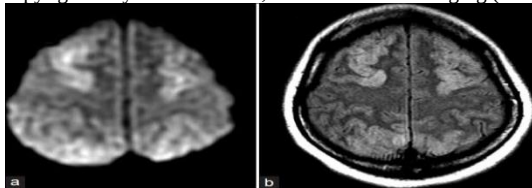

(B)

(Copyright: Hansberry DR, et.al, 2013)

Figure 3: (A) Diffusion tensor imaging (DTI), (B) Diffusion-weighted imaging (DWI)

Diffusion tensor imaging (DTI): In the brain, white matter pathways are visualized by using Diffusion tensor imaging (DTI) and have been exclusively used to show injury to the corticospinal tract, which is frequently, connected to chronic stroke patients with motor impairment (Zhu et al., 2010; Schaechter et al., 2009). The long-term outcome also has measured by using the technique of Diffusion tensor imaging (Schieber, 2003; Prabhakaran et al., 2008). The prediction of motor impairment and healing changed into progressed; now not only the pyramidal tract, however additionally the alternative motor fibres had been covered in the category of damage (Talelli et al., 2006).

4. Tissue Plasminogen Activator (Tpa)

Even though there's global harmony among sickness specialists and self-governing regulators concerning the utility of IV tissue plasminogen activator for exact measuring the acute ischemic stroke (Fang H et al., 2013; Wang X et al., 2003). Acute ischemic stroke is the reason for the neurologic deficits that typically arise in other disorders for which tPA has no advantage and can bring an elevated threat for haemorrhage (Saver J L et al., 2015). Patients with acute neurologic deficits admitted in the emergency department time are vital to formulate an immediate clinical evaluation if IV tPA is being taken into consideration (Yang Q.W et al., 2010; Teng W, 2009). Tissue Plasminogen Activator (per Food and Drug Administration label) administered within the short time window of 3 hours from symptom onset, may not allow physicians to make a correct prediction. National Institute of Stroke Scale, along with a CT scan to rule out haemorrhage has frequently found in the neurologic examination and incorporates the main components of the evaluation.



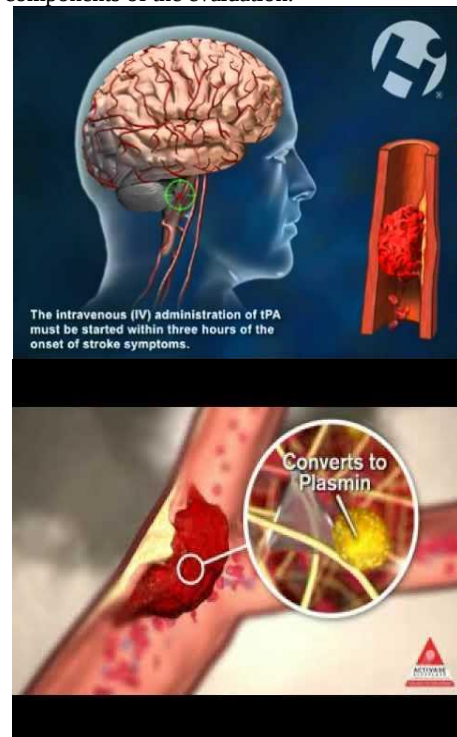

Copyright: Dr. Suhas Patil et.al

Figure 4: Tissue Plasminogen Activator (Tpa)

5. Electroencephalography (EEG)

EEG is beneficial for analysing brain feature effectively and hastily in complicated clinical settings and has been known for many years to provide insights into acute stroke results (Nunez and Srinivasan, 2006; Foreman and Claassen, 2012). EEG metrics in this context, together with declined fast rhythms and accelerated slow rhythms, are at once linked with neuronal

metabolism and so speedily replicate ischemic injury (Finnigan, S.P; Putten, M.J, (2013). In the recent research studies were reported that the behavioural variation in stroke and non-stroke populations analysed by the outperformed classical EEG methods using partial least squares regression (Wu et al. 2014, 2015).



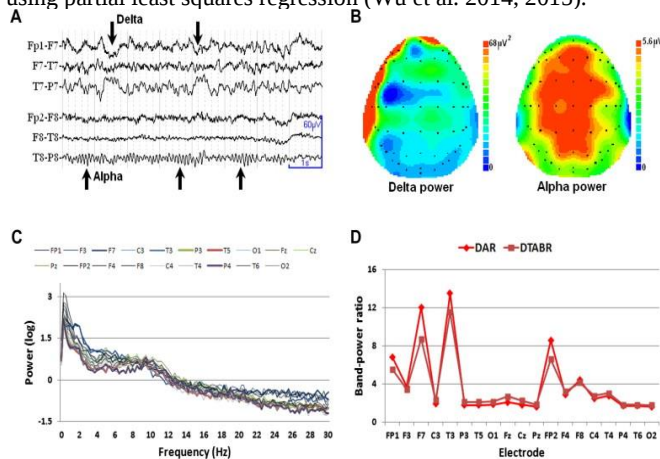

Copyright: Finnigan S and Van Putten MJ (2013)
Figure 5: Electroencephalography (EEG)

6. Transcranial Magnetic Stimulation (TMS)

The usage of transcranial magnetic stimulation (TMS) in stroke studies has increased dramatically over the past decade with emerging, and doubtlessly useful capabilities recognised (Escudero JV et al., 1998). The single pulse of transcranial magnetic stimulation is using to predict improvement of functions of motor activity after stroke and also the repetitive transcranial magnetic stimulation is helping for treatment and rehabilitation of patients based on the modification and excitability of the motor cortex (Kunz A et al., 2006). The recent literature revealed that the TMS is more useful in predicting and giving treatment after stroke onset. In a recent scenario, stroke is a leading source of people with disability. There are 50% of stroke survivors experiencing ongoing disability, and also there are 30 % of stroke survivors need more assistance to run their daily life after six months of stroke (Talelli P et al., 2009). Transcranial magnetic stimulation (TMS) is one of the famous, promising methods which may support the patients after stroke for the rehabilitation.



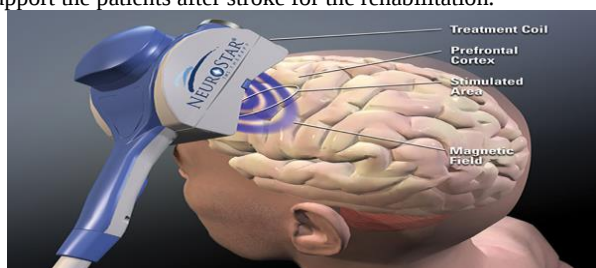

Copyright: <http://granthbrennermd.com>
Figure 6: Transcranial Magnetic Stimulation (TMS)

Transcranial magnetic stimulation is a non-invasive painless method when its applied in the part of the primary motor cortex, it is generating a downward torrent in the cortico-spinal pathway (Rapisarda G et al., 1996; Sasaki N et al., 2013) and the motor elicits muscles of the contralateral limb evoked potential.

7. Functional magnetic resonance imaging (fMRI)

Based on the blood flow changes brain activity has been measured. And also the method associated with the fact of that neuronal activation and cerebral blood flows are coupled (Golestani A. M, et al., 2013). When the person is using specific

brain part, the blood flow of the location also increases. A primary function of the fMRI is based on the blood-oxygen-level-dependent (BOLD) (Amemiya S et al., 2013; Lv Y et al., 2013). This degree is regularly corrupted with the aid of noise from numerous effects; as a give up the result, statistical techniques are used to extract the underlying sign. The following brain activation may be graphically represented by employing the use of way of colour-coding the strength of activation at some stage in the brain or the particular area studied.

This establishment of another pathway may be followed through the expansion of diverse techniques to address the innovative functional-anatomical scenario at the behavioural level. Moreover, the developing of fibres from current neurons and the pattern of new synapses should play a feature in lengthy-term recuperation (Carter A.R et al., 2010). The written instruction has given to the subjects on a monitor visible all the way through a mirror whether to move both hands, left or right in the upcoming task-block (Grefkes et al., 2008). The primary purpose for analysing both hands (unaffected and affected) in the fMRI task was to identify hand-specific differences in the interregional coupling. We, for this reason, taken into consideration movements of the unaffected hand as within-subject manipulate circumstance for moves of the affected hand.



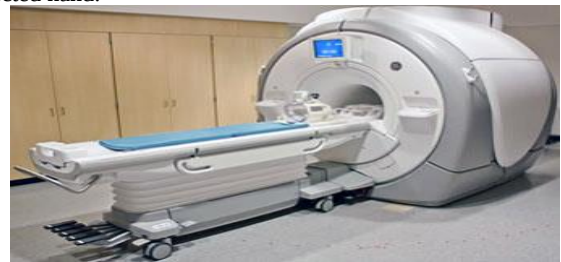

Copyright: 3.0T Scanners – GE MR 750 - UC San Diego Center for Functional MRI

Figure 7: Functional magnetic resonance imaging (fMRI)

8. Conclusion

Predicting the long-term functional outcomes in stroke is a tough task. Neuro-imaging techniques play a vital role in predicting clinical variables in both the hyper-acute and sub-acute conditions. Information from neuroimaging approaches must be combined with clinical data for prognosing and rehabilitating the stroke. Based on specific clinical factors and individual pathophysiology, large databases must be developed including both clinical and imaging data for individualised treatment. There was an unreliable prediction in the treatment of post-stroke motor impairment in humans related to a clear mechanistic framework and outcome. This study has answered most important clinical questions about stroke regarding technical advancement.

Financial Support: Nil.

Conflicts of Interest: There are no conflicts of interest.

References

- [1] Amemiya S, Kunimatsu A, Saito N & Ohtomo K, "Cerebral hemodynamic impairment: Assessment with resting-state functional MR imaging", *Radiology*, Vol.270, No.2, (2013), pp.548-555.
- [2] Bodle JD, Feldmann E, Swartz RH, Rumboldt Z, Brown T & Turan TN, "High-resolution magnetic resonance imaging: an emerging tool for evaluating intracranial arterial disease", *Stroke*, Vol.44, No.1, (2013), pp.287-292.
- [3] Campbell BC, Mitchell PJ, Kleinig TJ, Dewey HM, Churilov L, Yassi N & Wu TY, "Endovascular therapy for ischemic stroke with perfusion-imaging selection", *New England Journal of Medicine*, Vol.372, No.11, (2015), pp.1009-1018.
- [4] Carter AR, Astafiev SV, Lang CE, Connor LT, Rengachary J, Strube MJ & Corbetta M, "Resting interhemispheric functional magnetic resonance imaging connectivity predicts performance

- after stroke", *Annals of neurology*, Vol.67, No.3, (2010), pp.365-375.
- [5] Caso JR, Pradillo JM, Hurtado O, Lorenzo P, Moro MA & Lizasoain I, "Toll-like receptor 4 is involved in brain damage and inflammation after experimental stroke", *Circulation*, Vol.115, No.12, (2007), pp.1599-1608.
 - [6] Davalos A, Blanco M, Pedraza S, Leira R, Castellanos M, Pumar JM & Castillo J, "The clinical-DWI mismatch: a new diagnostic approach to the brain tissue at risk of infarction", *Neurology*, Vol.62, No.12, (2004), pp.2187-2192.
 - [7] Escudero JV, Sancho J, Bautista D, Escudero M & López-Trigo J, "Prognostic value of motor evoked potential obtained by transcranial magnetic brain stimulation in motor function recovery in patients with acute ischemic stroke", *Stroke*, Vol.29, No.9, (1998), pp.1854-1859.
 - [8] Fang H, Wang PF, Zhou Y, Wang YC & Yang QW, "Toll-like receptor 4 signaling in intracerebral hemorrhage-induced inflammation and injury", *Journal of neuroinflammation*, Vol.10, No.1, (2013), pp.1-10.
 - [9] Feigin VL, Krishnamurthi RV, Parmar P, Norrving B, Mensah GA, Bennett DA & Davis S, "Update on the global burden of ischemic and hemorrhagic stroke in 1990-2013: the GBD 2013 study", *Neuroepidemiology*, Vol.45, No.3, (2015), pp.161-176.
 - [10] Finnigan S & van Putten MJ, "EEG in ischaemic stroke: quantitative EEG can uniquely inform (sub-) acute prognoses and clinical management", *Clinical neurophysiology*, Vol.124, No.1, (2013), pp.10-19.
 - [11] Gasparotti R, Grassi M, Mardighian D, Frigerio M, Pavia M, Liserre R & Pezzini A, "Perfusion CT in patients with acute ischemic stroke treated with intra-arterial thrombolysis: predictive value of infarct core size on clinical outcome", *American journal of Neuroradiology*, Vol.30, No.4, (2009), pp.722-727.
 - [12] Golestani AM, Tymchuk S, Demchuk A, "Goodyear BG & VISION-2 Study Group, Longitudinal evaluation of resting-state FMRI after acute stroke with hemiparesis", *Neurorehabilitation and neural repair*, Vol.27, No.2, (2013), pp.153-163.
 - [13] Goyal M, Demchuk AM, Menon BK, Eesa M, Rempel JL, Thornton J & Dowlathshahi D, "Randomized assessment of rapid endovascular treatment of ischemic stroke", *New England Journal of Medicine*, Vol.372, No.11, (2015), pp.1019-1030.
 - [14] Jovin TG, Chamorro A, Cobo E, De Miquel MA, Molina CA, Rovira A & Millán M, "Thrombectomy within 8 hours after symptom onset in ischemic stroke", *New England Journal of Medicine*, Vol.372, No.24, (2015), pp.2296-2306.
 - [15] Hansberry DR, Agarwal N, Tomei KL & Goldstein IM, "Posterior reversible encephalopathy syndrome in a patient with a Chiari I malformation", *International Surgical neurology*, Vol.4, (2013).
 - [16] Heiss WD & Rosner G, "Functional recovery of cortical neurons as related to degree and duration of ischemia", *Annals of Neurology: Official Journal of the American Neurological Association and the Child Neurology Society*, Vol.14, No.3, (1983), pp.294-301.
 - [17] <http://granthbrennermd.com/2015/01/27/repetitive-transcranial-magnetic-stimulation-studied-for-stroke-rehab/>
 - [18] <http://mayfieldclinic.com/>
 - [19] <http://www.adam.com/about>
 - [20] <https://cfmriweb.ucsd.edu/UserTools/3T/>
 - [21] <https://www.cedars-sinai.edu/Patients/Programs-and-Services/Imaging-Center/For-Patients/Exams-by-Procedure/MRI/>
 - [22] Zhang J, Yang Y, Sun H & Xing Y, "Hemorrhagic transformation after cerebral infarction: current concepts and challenges", *Annals of translational medicine*, Vol.2, No.8, (2014), pp.1-7.
 - [23] König IR, Ziegler A, Bluhmki E, Hacke W, Bath PM, Sacco RL & Weimar C, "Predicting long-term outcome after acute ischemic stroke: a simple index works in patients from controlled clinical trials", *Stroke*, Vol.39, No.6, (2008), pp.1821-1826.
 - [24] Konstas AA, Goldmakher GV, Lee TY & Lev MH, "Theoretic basis and technical implementations of CT perfusion in acute ischemic stroke, part 1: theoretic basis", *American Journal of Neuroradiology*, Vol.30, No.4, (2009), pp.662-668.
 - [25] Lansberg MG, Straka M, Kemp S, Mlynash M, Wechsler LR, Jovin TG & Chang CW, "MRI profile and response to endovascular reperfusion after stroke (DEFUSE 2): a prospective cohort study", *The Lancet Neurology*, Vol.11, No.10, (2012), pp.860-867.
 - [26] Lin K, Rapalino O & Law M, "Accuracy of the Alberta Stroke Program Early CT Score during the first 3 hours of middle cerebral artery stroke: comparison of noncontrast CT, CT angiography source images, and CT perfusion", *AJNR Am J Neuroradiol.*, Vol.29, No.5, (2008), pp.931-936.
 - [27] Lv Y, Margulies DS, Cameron Craddock R, Long X, Winter B, Gierhake D & Villringer A, "Identifying the perfusion deficit in acute stroke with resting-state functional magnetic resonance imaging", *Annals of neurology*, Vol.73, No.1, (2013), pp.136-140.
 - [28] Ma N, Jiang WJ, Lou X, Ma L, Du B, Cai JF & Zhao TQ, "Arterial remodeling of advanced basilar atherosclerosis A 3-tesla MRI study", *Neurology*, Vol.75, No.3, (2010), pp.253-258.
 - [29] Nogueira RG, Lutsep HL, Gupta R, Jovin TG, Albers GW, Walker GA & Smith WS, "Trevo versus Merci retrievers for thrombectomy revascularisation of large vessel occlusions in acute ischaemic stroke (TREVO 2): a randomised trial", *The Lancet*, Vol.380, No.9849, (2012), pp.1231-1240.
 - [30] Patel SC, Levine SR, Tilley BC, Grotta JC, Lu M, Frankel M & Lyden PD, "Lack of clinical significance of early ischemic changes on computed tomography in acute stroke", *Jama*, Vol.286, No.22, (2001), pp.2830-2838.
 - [31] Rapisarda G, Bastings E, De Noordhout AM, Pennisi G & Delwaide PJ, "Can motor recovery in stroke patients be predicted by early transcranial magnetic stimulation?", *Stroke*, Vol.27, No.12, (1996), pp.2191-2196.
 - [32] Rosenberg GA, Estrada EY & Dencoff JE, "Matrix metalloproteinases and TIMPs are associated with blood-brain barrier opening after reperfusion in rat brain", *Stroke*, Vol.29, No.10, (1998), pp.2189-2195.
 - [33] Rabinstein A & Rundek T, "Prediction of outcome after ischemic stroke The value of clinical scores", *Neurology*, Vol.80, No.1, (2013), pp.5-16.
 - [34] Ryoo S, Park JH, Kim SJ, Kim GM, Chung CS, Lee KH & Bang OY, "Branch occlusive disease clinical and magnetic resonance angiography findings", *Neurology*, (2012).
 - [35] Sasaki N, Mizutani S, Kakuda W & Abo M, "Comparison of the effects of high- and low-frequency repetitive transcranial magnetic stimulation on upper limb hemiparesis in the early phase of stroke", *Journal of stroke and cerebrovascular diseases*, Vol.22, No.4, (2013), pp.413-418.
 - [36] Saver JL, Goyal M, Bonafe A, Diener HC, Levy EI, Pereira VM & Jansen O, "Stent-retriever thrombectomy after intravenous t-PA vs. t-PA alone in stroke", *New England Journal of Medicine*, Vol.372, No.24, (2015), pp.2285-2295.
 - [37] Saver JL, Jahan R, Levy EI, Jovin TG, Baxter B, Nogueira RG & Zaidat OO, "Solitaire flow restoration device versus the Merci Retriever in patients with acute ischaemic stroke (SWIFT): a randomised, parallel-group, non-inferiority trial", *The Lancet*, Vol.380, No.9849, (2012), pp.1241-1249.
 - [38] Talelli P, Greenwood RJ & Rothwell JC, "Arm function after stroke: neurophysiological correlates and recovery mechanisms assessed by transcranial magnetic stimulation", *Clinical neurophysiology*, Vol.117, No.8, (2006), pp.1641-1659.
 - [39] Teng W, Wang L, Xue W & Guan C, "Activation of TLR4-Mediated NFκB Signaling in Hemorrhagic Brain in Rats", *Mediators of inflammation*, (2009).
 - [40] Torres-Mozqueda F, He J, Yeh IB, Schwamm LH, Lev MH, Schaefer PW & Gonzalez RG, "An acute ischemic stroke classification instrument that includes CT or MR angiography: the Boston Acute Stroke Imaging Scale", *American Journal of Neuroradiology*, Vol.29, No.6, (2008), pp.1111-1117.
 - [41] Wang X, Lee SR, Arai K, Lee SR, Tsuji K, Rebeck GW & Lo EH, "Lipoprotein receptor-mediated induction of matrix metalloproteinase by tissue plasminogen activator", *Nature medicine*, Vol.9, No.10, (2003), pp.1313-1317.
 - [42] Wardlaw JM & Mielke O, "Early signs of brain infarction at CT: observer reliability and outcome after thrombolytic treatment systematic review", *Radiology*, Vol.235, No.2, (2005), pp.444-453.
 - [43] Wintermark M, Ko NU, Smith WS, Liu S, Higashida RT & Dillon WP, "Vasospasm after subarachnoid hemorrhage: utility of perfusion CT and CT angiography on diagnosis and management", *American journal of neuroradiology*, Vol.27, No.1, (2006), pp.26-34.
 - [44] Yang QW, Wang JZ, Li JC, Zhou Y, Qi Z, Lu FL & Xiang J, "High-mobility group protein box-1 and its relevance to cerebral ischemia", *Journal of Cerebral Blood Flow & Metabolism*, Vol.30, No.2, (2010), pp.243-254.